cambridge.org/cty

Original Article

Cite this article: Tranchita E, Cafiero G, Giordano U, Gentili F, Turchetta A, Cantarutti N, Cicenia M, Battipaglia I, Di Mambro C, Baban A, Secinaro A, and Drago F (2024) The role of Italian pre-participation screening in early detection of cardiomyopathies: what is the meaning of T wave inversion in young athletes? *Cardiology in the Young* **34**: 2094–2099. doi: 10.1017/S1047951124025393

Received: 23 January 2024 Revised: 20 April 2024 Accepted: 11 May 2024 First published online: 13 September 2024

Keywords:

young athletes; T wave inversion; cardiomyopathy; competitive sport; health; pre-participation screening

Corresponding author:

E. Tranchita; Email: eliana.tranchita@opbg.net

 $\ensuremath{\mathbb{C}}$ The Author(s), 2024. Published by Cambridge University Press.



The role of Italian pre-participation screening in early detection of cardiomyopathies: what is the meaning of T wave inversion in young athletes?

Eliana Tranchita¹, Giulia Cafiero¹, Ugo Giordano¹, Federica Gentili¹, Attilio Turchetta¹, Nicoletta Cantarutti², Marianna Cicenia², Irma Battipaglia², Corrado Di Mambro², Anwar Baban³, Aurelio Secinaro⁴, and Fabrizio Drago²

¹Sports Medicine Unit, Bambino Gesù Children's Hospital IRCCS, Rome, Italy; ²Paediatric Cardiology and Cardiac Arrhythmias Unit, Bambino Gesù Children's Hospital IRCCS, Rome, Italy; ³Rare Diseases and Medical Genetics Unit, Bambino Gesù Children's Hospital IRCCS, Rome, Italy and ⁴Advanced Cardiothoracic Imaging Unit, Bambino Gesù Children's Hospital IRCCS, Rome, Italy

Abstract

Introduction: The presence of T wave inversion on screening electrocardiogram may represent an early sign of cardiomyopathies in athletes. This finding even in very young athletes can generate some suspicion and may determine a contraindication to practice competitive sport. The aim of this study is to evaluate the prevalence of T wave inversion in a population of young competitive athletes and determine whether they can be associated with the occurrence of cardiomyopathies in the absence of other pathological features. Methods: A prospective crosssectional study was carried out and 581 subjects were screened for competitive sport eligibility. Based on inclusion/exclusion criteria, 53 athletes showed T wave inversion and they were selected to undergo further investigations. Results: In 32,1% of cases, we have identified the cause of T wave inversions and we suspended them from competition. In particular, in 15% of athletes who showed T wave inversions, we found cardiomyopathies. Discussion: Prevalence of T wave inversion in this population of athletes was 9,1%. At the end of second and third-level evaluations, eight athletes with T wave inversion showed an early form of cardiomyopathy and were suspended from competitive sport. Most of them showed T wave inversion in inferolateral leads on electrocardiogram. Conclusion: The probability that competitive athletes have a concealed cardiomyopathy is low, but not negligible. Pre-participation screening for competitive sport activity represents an excellent opportunity to early identify cardiomyopathies and other pathologies that increase the risk of sudden death in apparently healthy young athletes.

T wave inversions were defined as a negative T-wave $\geq 1 \text{ mm}$ in depth in two or more contiguous leads, with exclusion of leads aVR, III, and V1.¹ The current literature reports a T wave inversion prevalence of 2% in young general population (16–35 years).² about 3% in young athletes³ and 5–16% in younger children.^{4,5}

Since the presence of T wave inversions can represent one of the criteria for the diagnosis of arrhythmogenic right ventricular cardiomyopathy and other cardiomyopathies,⁶ this finding is subject to scrupulous attention by cardiologists. A comparison was made in the application of diagnostic criteria for arrhythmogenic right ventricular cardiomyopathy in young athletes with and without T wave inversions and in subjects affected by arrhythmogenic right ventricular cardiomyopathy.⁷ The results showed that isolated anterior T wave inversions do not discriminate between patients with arrhythmogenic right ventricular cardiomyopathy and healthy athletes. So T wave inversions could be a diagnostic criterion for arrhythmogenic right ventricular cardiomyopathy but it is also a common feature of the so-called "athlete's heart." We know from literature that the morphological characteristics of the athlete's heart may overlap with some structural and electrical cardiac diseases⁸ and that adding second and thirdlevel exams can help to differentiate the two conditions. T wave inversions may also represent an early sign of hypertrophic cardiomyopathy⁹ but diagnosis is often associated with other electrocardiographic signs and echocardiographic evidences. The latest research carried out on the paediatric population reveals that T wave inversions are found more frequently in the anterior precordial leads (V1-V3) than in the inferior-lateral leads; in particular, those in the anterior leads are considered a normal finding in children, which disappear with growth in most cases.^{3–5} On the other hand, inferior-lateral T wave inversions are not so frequent, they tend to persist and may represent an early sign of cardiomyopathy.^{3-5,10,11}

The aim of this study was to evaluate the prevalence of T wave inversions in a population of young competitive athletes and determine whether T wave inversions can be associated

with the occurrence of cardiomyopathies in the absence of familiarity for cardiomyopathy, symptoms, and other anomalies in electrocardiogram.

Materials and methods

Study design

A prospective cross-sectional study was carried out over 18 months, at Bambino Gesù Children's Hospital in Rome, Italy. Athletes were enrolled in the study during pre-participation screening for competitive sport performed in our institution. The study conforms to the ethical principles of the Good Clinical Practice, was conducted according to the Helsinki Declaration and its later amendments, and was approved by the Ethics Committee of Bambino Gesù Children's Hospital (protocol code 2799_OPBG_2022), following the current Italian regulations. Moreover, all subjects and their parents were verbally informed about the aim and the procedures of the study and signed a written informed consent. All participants were assured about the anonymity of data and that the data would have been processed for scientific purposes and in an aggregate manner.

Subjects

Patients were enrolled in the study if they met the following inclusion criteria:

- 8-18 years old
- \geq 5 hours per week of competitive sport
- Asymptomatic
- Absence of familiarity with cardiomyopathy
- T wave inversions > 1 mm in two or more leads at baseline electrocardiogram and/or after 3-minute step test effort electrocardiogram

Exclusion criteria were:

- T wave inversions only in V1-V2 leads
- · History of CHD
- Known coronary artery anomalies
- Bronchial asthma diagnosis
- Children with infectious disease in the previous 2 months

Study protocol

The study population underwent pre-participation evaluation. That included a thorough history taking, physical examination, spirometry, and a 12-lead electrocardiogram both at rest and after a step test (submaximal effort test in which the athlete goes up and down a step for a continuous duration of 3 minutes).

Patients meeting the inclusion criteria underwent further evaluation:

- Second level: Trans-thoracic echocardiogram, exercise stress test on treadmill or cycle-ergometer (reaching at least 85% of age-predicted maximal heart rate), and 24h Holter electro-cardiogram monitoring (including 1-hour training session).
- Third level: Cardio-MRI and/or Cardio-CT

At the end of this evaluation, a board of expert cardiologists and sport physicians decided about the eligibility for competitive sport.

Table 1. TWIs localization on ECO	Γable 1.	TWIs	localization	on	ECG
-----------------------------------	----------	------	--------------	----	-----

TWIs Localisation	Rest ECG	Step Test ECG	
No VR Abnormalities	14	0	
Infero-Lateral	23	31	
Inferior	3	6	
Lateral	3	4	
Diffuse	6	6	
Anterior (V1–V4)	4	6	

 $\mathsf{TWIs} = \mathsf{T} \text{ wave inversion; } \mathsf{ECG} = \mathsf{electrocardiogram; } \mathsf{VR} = \mathsf{ventricular repolarization.}$

Statistical analysis

Data analysis was performed using the SPSS ver.21 statistical programme International Business Machine Corporation. The normal distribution of continuous variables was verified by Kolmogorov-Smirnov test. For continuous variables, mean \pm standard deviation was reported, while categorical data were expressed as absolute numbers and percentages. Mean differences were investigated by analysis of variance in case the normal distribution of the data occurred, or through Wilcoxon Signed Rank test for data not normally distributed. The results were considered statistically significant with p < 0.05

Results

During the recruitment period, 581 consecutive athletes were screened for competitive sport eligibility. All subjects came from the European geographical area. Fifty-three patients met the inclusion criteria (9,1%) and were selected for this study. The mean age was 15.3 ± 2.75 years old and 79.2% of them were male. The majority of the study population was normal weight (mean body mass index 20,7 ± 4,2 kg/m²).

Pre-participation screening

Thirty-nine athletes showed T wave inversions at baseline electrocardiogram. T wave inversions persisted during the step test in 16 cases and disappeared or regressed (T waves looked less negative) in 23. Fourteen athletes had T wave inversions after 3-minute step test.

All patients showed a normal corrected QT interval both at rest and during the recovery stage of exercise. T wave inversion localization is reported in Table 1.

Second-level evaluation

All 53 subjects underwent second-level evaluation.

T wave inversions disappeared during maximal exercise test in 23 cases, persisted in 15, and worsened in the remaining 15 (T waves became deeply negative).

Twenty-four-hour Holter electrocardiogram monitoring did not show significant arrhythmias.

Thirty-two athletes showed a normal trans-thoracic echocardiogram. Twenty-one athletes showed structural abnormalities: bicuspid aorta (1), atrial septal defect (1), ventricular septal defect (1), hypertrophied localised area of left ventricle (16), and enlarged left atrium and/or left ventricle (3).

Third-level evaluation

Thirty-nine athletes underwent cardio-MRI, 21 athletes underwent cardio-CT, and 11 underwent both instrumental tests.

Cardiac-Magnetic Resonance Imaging showed myocarditis in two cases (based on Lake Louise Criteria 2018),¹² a suspected cardiomyopathy in seven (moderate-severe ventricular dilatation with ventricular systolic function reduction, increase in mid-apical lateral trabeculation and associated parietal thinning, and myocardial mass at the upper limits with thickening of the ventricular walls), mild anomalies in 18 (mild harmonic ventricular dilatation with preserved ventricular systolic function, mild apical hypertrabeculation of the left ventricle, and dispersed appearance of the papillary muscles insertion), and it was normal in the remaining 12 athletes.

Cardio-CT showed anomalies of right coronary arteries origin in two, a left anterior descending coronary myocardial bridge in five, and normal origin and course of coronary arteries in the remaining 14 athletes.

Finally, among the 47 subjects who underwent the third-level evaluation, cardiac pathologies were excluded in 24 athletes who were readmitted to competitive activity with regular follow-up. The other athletes were temporarily excluded from sports activities due to suspected cardiac anomalies related to the T wave inversions.

After third-level exams, a total of 23 athletes were referred to cardiomyopathy specialists because they showed suspected anomalies at Cardiac-Magnetic Resonance Imaging or mild anomalies of non-univocal interpretation. At the end of the specialist evaluation, based on the second and third-level exams, cardiomyopathy was excluded in eight athletes, eight were diagnosed with either dilated or hypertrophic cardiomyopathy, and in seven athletes, cardiomyopathy diagnosis remained dubious (Fig. 1).

We observed that the greater the abnormalities at the cardio-MRI, the greater the possibility that they represented a sign of cardiomyopathy (see Table 2).

Cardiomyopathy cases have been definitively suspended from competitive sport activity. The other athletes continued their sporting activity albeit with close follow-up over time. Among the cases of cardiomyopathy, three dilated Cardiomyopathy and five hypertrophic Cardiomyopathy were reported. In seven of eight cases, echocardiogram showed in advance signs of pathology.

We analysed the localization of T wave inversions of athletes evaluated by cardiomyopathy specialists. The T wave inversions in cardiomyopathy or suspicious cases were both located in the inferior-lateral leads.

Of the 53 subjects enrolled in the study, 17 (32.1%) had an identified cause of T wave inversions and needed to suspend competitive activity (two due to myocarditis; two because of anomalous origin of the coronary arteries; five because of myocardial bridge and eight with cardiomyopathies). So, in 32,1% of cases, we have identified the cause of T wave inversions (see Fig. 2). In 36 athletes, we were not able to identify a clear cause for the T wave inversions, and they were therefore allowed to continue competitive activities with appropriate follow-up with different timing: 6 months in subjects with mild anomalies at echocardiogram and/or Cardiac-Magnetic Resonance Imaging, and 12 months in those athletes who showed a normal echocardiogram and/or Cardiac-Magnetic Resonance Imaging.

Discussion

A prospective cross-sectional study was conducted in a group of 581 very young competitive athletes who showed T wave inversions during pre-participation screening. These athletes were asymptomatic and were always found eligible at previous evaluations. A 53-subject sample was investigated through second and third-level instrumental exams with the aim of excluding an early onset of cardiomyopathy, which might contraindicate the practice of competitive sport.

Our results showed T wave inversions in 53 athletes equal to 9,1% of the study population similar to current literature.^{2–4,11} Eight athletes presenting with T wave inversions were diagnosed with an early onset of cardiomyopathy.

We also noticed that T wave inversions were mainly located in the infero-lateral leads (58,5%). Other distributions included: inferior leads (11,3%), lateral leads (7,5%), anterior leads (11,3%), or diffuse (11,3%). These findings differ from what has been described in current literature,^{2,4,10} likely due to our decision to exclude from the instrumental investigations those athletes who showed T wave inversions in V1-V2 leads only. Previous $\mathsf{studies}^{\mathsf{5},\mathsf{10},\mathsf{13}}$ have infact shown that these alterations are often found in very young athletes and they rarely hide an underlying cardiomyopathy. We also included those subjects in which the "anterior" localization was extended up to V1-V4. Most of the T wave inversions (73,6%) were evident at baseline electrocardiogram; however, a small percentage of cases were elicited by physical effort (step test). This finding suggests how a simple tool like the step test can be useful in detecting additional cases of T wave inversions.

The majority of athletes with T wave inversions at preparticipation screening showed normal echocardiogram and/or cardio-MRI. We suspended from competitive activity all those athletes in whom we found a cause of T wave inversions that could represent a risk factor for sudden cardiac death. In particular, we suspended two athletes with anomalous origin of the coronary arteries (right coronary artery originating above the commissural junction between the left and right aortic sinuses, with a slit-like ostium and intramural course and hypoplasia of the first section); five athletes showed a left anterior descending artery myocardial bridge (>1 cm in length and \geq 3 mm in depth). None of these athletes required surgery but they were excluded from competitive sports practice in accordance with the Italian guidelines for sport eligibility.¹⁴ Two athletes showed signs of myocarditis, so they were temporarily suspended from competitive sport and their eligibility will be reviewed over time, based on recovery from the acute inflammatory phenomenon and the presence of any sequelae of disease. Lastly, eight athletes showed an early onset of cardiomyopathy, and the rest of the study population was admitted to competitive sport with a 6-12 months follow-up.

None of the athletes with T wave inversions showed significant arrhythmic events on 24h Ambulatory electrocardiogram. Malignant arrhythmias were not observed even during step tests or ergometric tests.

At the end of evaluations, eight athletes (15% of subjects with T wave inversions) were suspended from competitive sport due to cardiomyopathy. This percentage seems high compared to what is currently reported in literature;^{15,16} however, these results are in line with what was demonstrated by Sheik¹⁷ who observed cardiomyopathy in 21% of young athletes with T wave inversions. The study population in that case was not as young as ours, showing a mean age of 25.1 ± 7.1 years old. The high percentage of

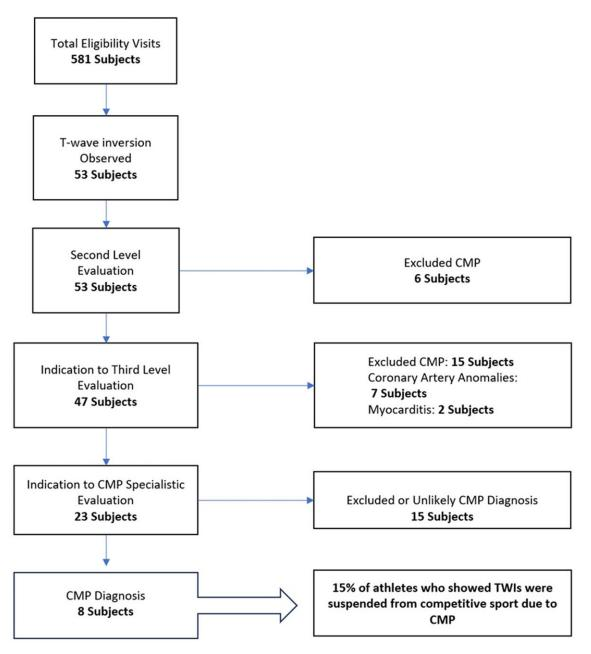

Figure 1. Flow-chart to identify cardiomyopathies.

suspicious cases we found is probably due to the easy access to advanced exams and assessments in our high-level centre, which facilitates us to reach early diagnoses before the disease fully develops.

The Italian pre-participation screening is confirmed as a simple, inexpensive, and valid tool for the early detection of cardiomyopathy. It has allowed identification of subjects who could be at risk of sport-induced sudden cardiac death. Our results reiterate, as sustained by previous studies, that electrocardiogram anticipates the diagnosis of cardiomyopathy before it fully manifests on cardiovascular image tools.^{18,19}

Second-level diagnostic investigations were suggested for cases with evident electrocardiogram abnormalities (T wave inversions) while third-level diagnostic investigations were reserved for an even smaller number of subjects who showed persistence or worsening of T wave inversions during effort or ST segment alterations on electrocardiogram that led to the suspicion of an ischaemic cause of T wave inversions. By following this pathway, it is possible to optimise resources and focus our attention on those few cases that warrant further investigations in order to rule out risk factors for sudden cardiac death. Our management of athletes with T wave inversions is completely comparable to what Wilson suggested in his work.³

Clinical implications derived from our study are that apparently healthy athletes who showed T wave inversions during preparticipation evaluation for competitive sport need further investigation before they are deemed eligible. Particular attention must be paid to those athletes who show T wave inversions in the infero-lateral leads and significant abnormalities on the echocardiogram. They warrant a third-level diagnostic investigation and a multidisciplinary evaluation. The question is whether or not to permit competitive activity in athletes with

Table 2. Outcomes after third-level evaluation (23 athletes)

	Dilated CMP (n.3)	Hypertrophic CMP (n.5)	Doubtful CMP (n.7)	Excluded CMP (n.8)	Total
Gender (M/F)	3 M/0 F	5 M/0 F	6 M/1 F	7 M/1 F	21 M/2 F
Mean Age (Years)	14.9 ± 2.5	15.9 ± 1.1	15.7 ± 1.8	16.8 ± 3.5	
TWIs Localisation					
Inferior Leads	0	1	1	1	3
Lateral Leads	0	1	0	1	2
Inf-Lat Leads	1	3	6	4	14
Anterior	0	0	0	2	2
Diffuse	2	0	0	0	2
C-MRI outcomes					
Mild anomalies	1	1	6	8	16
Suspected anomalies	2	4	1	0	7

M = male; F = female; CMP = cardiomyopathies; C-MRI = Cardio-MRI; Inf-Lat = Inferior-lateral.

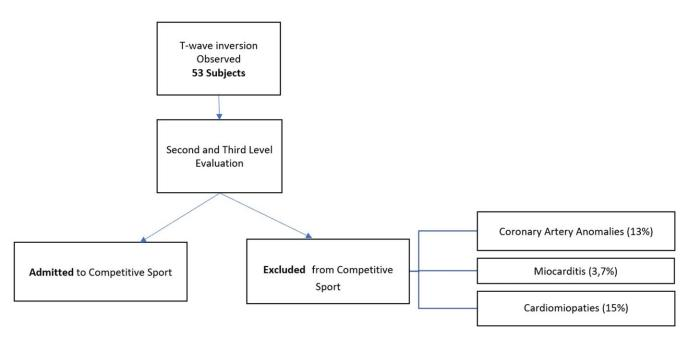

Figure 2. Causes of suspension from competitive activity in athletes with T wave inversions.

T wave inversions. Our opinion is that we must first exclude any risk factors for sudden cardiac death and then it is possible to give eligibility with close follow-up. It is important to re-evaluate athletes with T wave inversions and structurally normal hearts over time, to verify their conditions remain stable and safe. If any change occurs, then it would be appropriate to modify the decision on their eligibility in order to prevent adverse events.

The strength of this study is that, for the first time, a network of specialists was created for the diagnosis, follow-up, and management of these patients with T wave inversions in order to continue practicing sports in total safety. Further long-term follow-up is needed to evaluate over time any disease progression or new diagnoses in those patients who currently only show T wave inversions on the electrocardiogram. Longitudinal studies could help us make the right decisions in regard to the eligibility of these athletes for competitive sport. Study limitation is that it involved only White athletes and we were therefore not able to make a comparison with Black athletes who have electrocardiographic variants of ventricular repolarization.²⁰ It would be very useful in the future to be able to compare these two populations and understand whether they show overlapping electrocardiographic patterns in the initial forms of cardiomyopathies. A larger study population is needed to confirm the prevalence of T wave inversions in competitive younger athletes and how often these are the first signs of a cardiomyopathy in asymptomatic subjects.

Conclusion

In rare cases, T wave inversions can represent early onset of cardiomyopathy. Pre-participation screening represents an opportunity to highlight early-stage cardiomyopathies. Prevalence of T wave inversions in our population of young competitive athletes was 9,1%. Our study highlights that the T wave inversions in inferior-lateral leads need to be explored in greater detail in young athletes. In particular, we observed that 15% of athletes who showed T wave inversions presented cardiomyopathies. These athletes were suspended from competitive sport in order to reduce the risk of sudden cardiac death. The remaining athletes with T wave inversions and apparently healthy hearts will be subjected to close instrumental follow-up to see if their conditions will change over time. The need has emerged to create a network of specialists who can properly manage patients with T wave inversions over time, allowing them to practice physical activity safely and carrying out the appropriate re-evaluation at the right time. Future studies should examine larger and heterogeneous population of athletes with T wave inversions with a longer followup to better assess outcomes.

Acknowledgements. None.

Financial support. This work was supported by the Italian Ministry of Health with Current Research national funds for the three-year period 2022–2024 (Directorial Decree of December 22, 2022) and by Bambino Gesù Children's Hospital Foundation 5x1000 Funds for health and scientific research n. 20225_MULTI_CAFI1.9 for the two-year period 2022–2023.

Competing interests. None.

Ethical standard. The authors declare that all procedures contributing to this work comply with the ethical standards of the relevant national guidelines on human experimentation and with the Helsinki Declaration of 1975, as revised in 2008, and has been approved by Ethics Committee of Bambino Gesù Children's Hospital (protocol code 2799_OPBG_2022).

References

- Sharma S, Drezner JA, Baggish A, et al. International recommendations for electrocardiographic interpretation in athletes. Eur Heart J 2018; 39: 1466–1480.
- Malhotra A, Dhutia H, Gati S, et al. Anterior T-wave inversion in young white athletes and nonathletes: prevalence and significance. J Am Coll Cardiol 2017; 69: 1–9.
- Wilson MG, Sharma S, Carré F, et al. Significance of deep T-wave inversions in asymptomatic athletes with normal cardiovascular examinations: practical solutions for managing the diagnostic conundrum. Br J Sports Med 2012; 46: i51–8.
- Migliore F, Zorzi A, Michieli P, et al. Prevalence of cardiomyopathy in italian asymptomatic children with electrocardiographic T-wave inversion at preparticipation screening. Circulation 2012; 125: 529–538.

- D'Ascenzi F, Anselmi F, Berti B, et al. Prevalence and significance of T-wave inversion in children practicing sport: a prospective, 4-year follow-up study. Int J Cardiol 2019; 279: 100–104.
- Corrado D, Zorzi A, Cipriani A, et al. Evolving diagnostic criteria for arrhythmogenic cardiomyopathy. J Am Heart Assoc 2021; 10: e021987.
- Zaidi A, Sheikh N, Jongman JK, et al. Clinical differentiation between physiological remodeling and arrhythmogenic right ventricular cardiomyopathy in athletes with marked electrocardiographic repolarization Anomalies. J Am Coll Cardiol 2015; 65: 2702–2711.
- Palermi S, Cavarretta E, D'Ascenzi F, et al. Athlete's heart: a cardiovascular step-by-step multimodality approach. Rev Cardiovasc Med 2023; 24: 151.
- Elliott PM, Anastasakis A, Borger MA, et al. 2014 ESC guidelines on diagnosis and management of hypertrophic cardiomyopathy: the task force for the diagnosis and management of hypertrophic cardiomyopathy of the european society of cardiology (ESC). Eur Heart J 2014; 35: 2733–2779.
- D'Ascenzi F, Anselmi F, Adami PE, Pelliccia A. Interpretation of T-wave inversion in physiological and pathological conditions: current state and future perspectives. Clin Cardiol 2020; 43: 827–833.
- McClean G, Riding NR, Ardern CL, et al. Electrical and structural adaptations of the paediatric athlete's heart: a systematic review with meta-analysis. Br J Sports Med 2018; 52: 230–230.
- Ferreira VM, Schulz-Menger J, Holmvang G, et al. Cardiovascular magnetic resonance in nonischemic myocardial inflammation: expert recommendations. J Am Coll Cardiol 2018; 72: 3158–3176.
- Anselmi F, Cangiano N, Fusi C, et al. The determinants of positivization of anterior T-wave inversion in children. J Sports Med Phys Fitness 2021; 61: 1548–1554.
- 14. Federazione Medico Sportiva Italiana; Società Italiana di Cardiologia dello Sport; Associazione Nazionale Medici Cardiologi Ospedalieri; Società Italiana di Cardiologia; Associazione Nazionale Cardiologi Extraospedalieri. Protocolli cardiologici per il giudizio di idoneità allo sport agonistico (COCIS). 6th edn. CESI, Italy. 2023.
- Lee TM, Hsu DT, Kantor P, et al. Pediatric cardiomyopathies. Circ Res 2017; 121: 855–873.
- Lipshultz SE, Law YM, Asante-Korang A, et al. Cardiomyopathy in children: classification and diagnosis: a scientific statement from the American heart association. Circulation 2019; 140: 9–68.
- Sheikh N, Papadakis M, Wilson M, et al. Diagnostic yield of genetic testing in young athletes with T-wave inversion. Circulation 2018; 138: 1184–1194.
- Calò L, Martino A, Tranchita E, et al. Electrocardiographic and echocardiographic evaluation of a large cohort of peri-pubertal soccer players during pre-participation screening. Eur J Prev Cardiol 2019; 26: 1444–1455.
- Silvetti E, Lanza O, Romeo F, et al. The pivotal role of ECG in cardiomyopathies. Front Cardiovasc Med 2023; 10: 1178163.
- Davis AJ, Semsarian C, Orchard JW, et al. The impact of ethnicity on athlete ECG interpretation: a systematic review. J Cardiovasc Dev Dis 2022; 9: 183.